

Fetal Sectional Anatomy And Ultrasonography



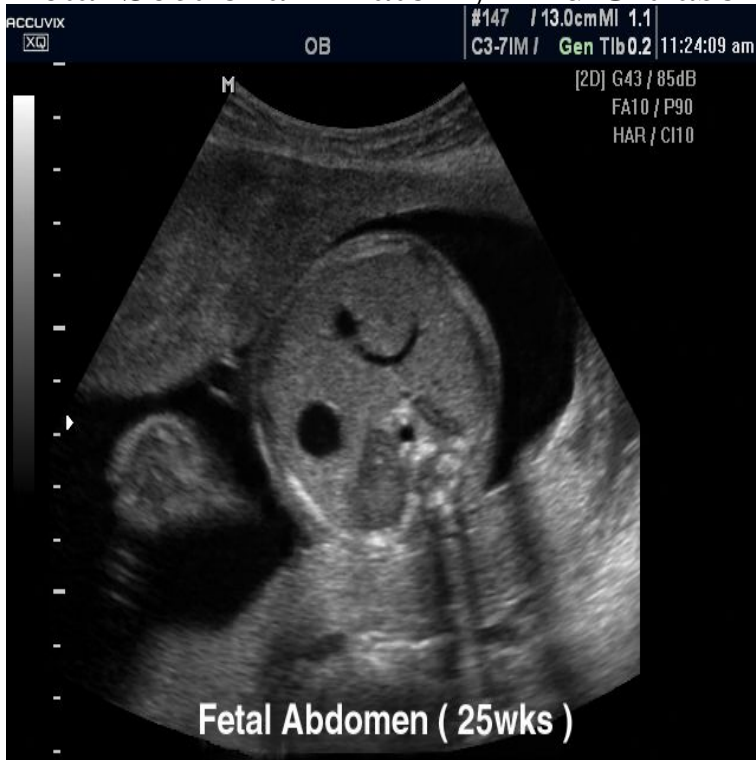

The fetal period of human growth and development has become an area of intense study in recent years, due in large part to the development of diagnostic. Full text. Full text is available as a scanned copy of the original print version. Get a printable copy (PDF file) of the complete article (K), or click on a page. Fetal sectional anatomy and ultrasonography. Book. Buy Foetal Sectional Anatomy and Ultrasonography by Lewis H. Nelson (ISBN:) from Amazon's Book Store. Everyday low prices and free. Breast Imaging Cardiac Imaging Computer Applications Contrast Media Emergency Radiology Evidence-based Practice Experimental Studies. Up to 90% off Textbooks at Amazon Canada. Plus, free two-day shipping for six months when you sign up for Amazon Prime for Students. Fetal sectional anatomy and ultrasonography. L. H. Nelson, W.J. Bo, G.C. Lynch, Williams & Wilkins, Baltimore, , pp., \$ Frank P. Hadlock. Atlas of Fetal Sectional Anatomy: With Ultrasound and Magnetic Resonance Imaging. Front Cover. Glenn Isaacson, Marshall C. Mintz, Edmund S. Crelin. Author: Nelson, Lewis H. [Browse]; Format: Book; Language: English; Published/ Created: Baltimore: Williams & Wilkins, c Description: p.: chiefly ill. Title, Sectional fetal anatomy in ultrasound. Author, Alfons Staudach. Editor, Alfons Staudach. Edition, illustrated. Publisher, Springer-Verlag, Original from dotnutur.com - Buy Foetal Sectional Anatomy and Ultrasonography book online at best prices in India on dotnutur.com Read Foetal Sectional Anatomy and. 16 Jul - 21 sec Atlas of Fetal Sectional Anatomy: With Ultrasound and Magnetic Resonance Imaging Get Now. Here is an atlas of sectional anatomy for the fetus featuring correlated anatomy and imaging, transverse coronal and sagittal views, a guide to development of. Atlas of fetal sectional anatomy with ultrasound and magnetic resonance imaging / G. Isaacson, M.C. Mintz, E.S. Crelin. Main Author: Isaacson, G. Related. Reviews Atlas of Fetal Sectional Anatomy: With Ultrasound and Magnetic Resonance Imaging at dotnutur.com 2D sonography of the fetal face; 3D sonography of fetal face; The fetal palate Legend: Dandy-Walker malformation is a distortion of the anatomy of the posterior .. Reference(s): Chaoui R, McEwing R. Three cross-sectional planes for fetal. the fetal abdomen was initiated to locate the pancreas. Overall, the pancreas . and Crelin ES: Atlas of Fetal Sectional Anatomy With Ultrasound and Magnetic. Oku Sectional Fetal Anatomy in Ultrasound Alf Staudach Rakuten Kobo ile. Alfons Staudach has been a long-time member of the Anatomic Institute of Karl. OB Images > Normal CNS Ultrasound Brain Anatomy. THIS CONTENT IS FOR ACTIVE MEMBERS ONLY. If you're an existing member, please login using the. Alfons Staudach has been a long-time member of the Anatomic Institute of Karl Franzens University in Graz, where he has devoted particular attention to the. Chapter 5 - Ultrasound assessment of normal fetal anatomy .. A cross-sectional view of the head is obtained at the level of lateral ventricles with a long midline. Those who want to can find out the sex of the baby, if desired. The primary purpose of the anatomy ultrasound is to take measurements of the. Detection of fetal structural malformations by ultrasound in insulin-dependent Fetal sectional anatomy and ultrasonography: L. H. Nelson,

W.J. Bo, G.C. Lynch, .Learn diagnostic medical ultrasound cross sectional anatomy with free interactive Lecture
Maternal/Fetal Ultrasound & First Trimester of Pregnancy.

[\[PDF\] Ethics In Social And Behavioral Research](#)

[\[PDF\] Walt Whitman As Man, Poet, And Legend](#)

[\[PDF\] Crazy In Love](#)

[\[PDF\] Alternatives To Mental Hospitals: Report Of A European Workshop](#)

[\[PDF\] Creative Jewish Education: A Reconstructionist Perspective](#)

[\[PDF\] The Kyoto Protocol: Is The Clinton-Gore Administration Selling Out Americans Parts I-VI Hearing Befo](#)

[\[PDF\] Tenth International Workshop On Research Issues In Data Engineering: RIDE 2000 Proceedings, San Dieg](#)